



# Acute Rhythm Recognition, Electrotherapy and Stable Treatment

**Jason Ferguson, BPA, NRP**

Central Virginia Community College, Public Safety Programs Head  
Amherst County Department of Public Safety, Paramedic  
Centra One, Flight Paramedic

“Medtronic Connect ([www.MedtronicConnect.com](http://www.MedtronicConnect.com)) is provided as an educational service by Medtronic for use by practicing physicians, allied healthcare professionals; by educators at accredited, not-for-profit educational institutions; and by Medtronic employees and distributors. These individuals are invited to view, download and use materials from this web site for non-commercial, educational activities for other physicians, allied healthcare professionals, patients and communities. Materials on this website are provided for general educational purposes only and should not be considered the exclusive source for this type of information. “



## Objectives

- Identify the components that make up the electrical pathway known as the conduction system
- State the 5 phases of action potential
- Describe the mechanisms causing rhythm disorders
- Identify rhythm disorders on an EKG

# THE CONDUCTION SYSTEM

The background of the slide features a semi-transparent anatomical illustration of a human torso, focusing on the chest area. The heart is centrally located, with its major vessels and the network of the conduction system visible. Overlaid on this illustration are two ECG (heart rate) lines: a red one on the left and a green one on the right. A bright, glowing light source is positioned near the heart, creating a lens flare effect. The entire scene is set against a dark blue background with a subtle grid pattern.



# Heart Beat Anatomy

Sinus Node  
(SA Node)



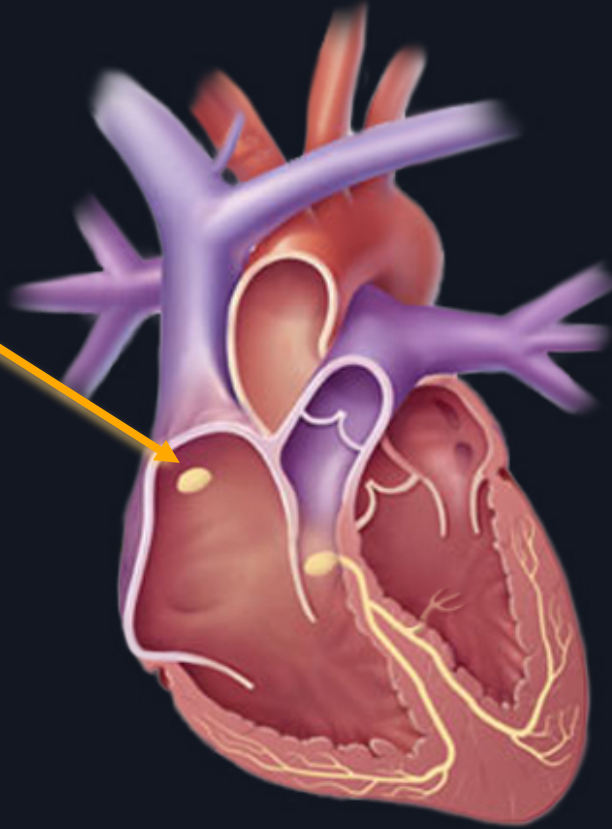

## SINUS NODE

- The Heart's 'Natural Pacemaker'
  - 60-100 BPM at rest

# Heart Beat Anatomy



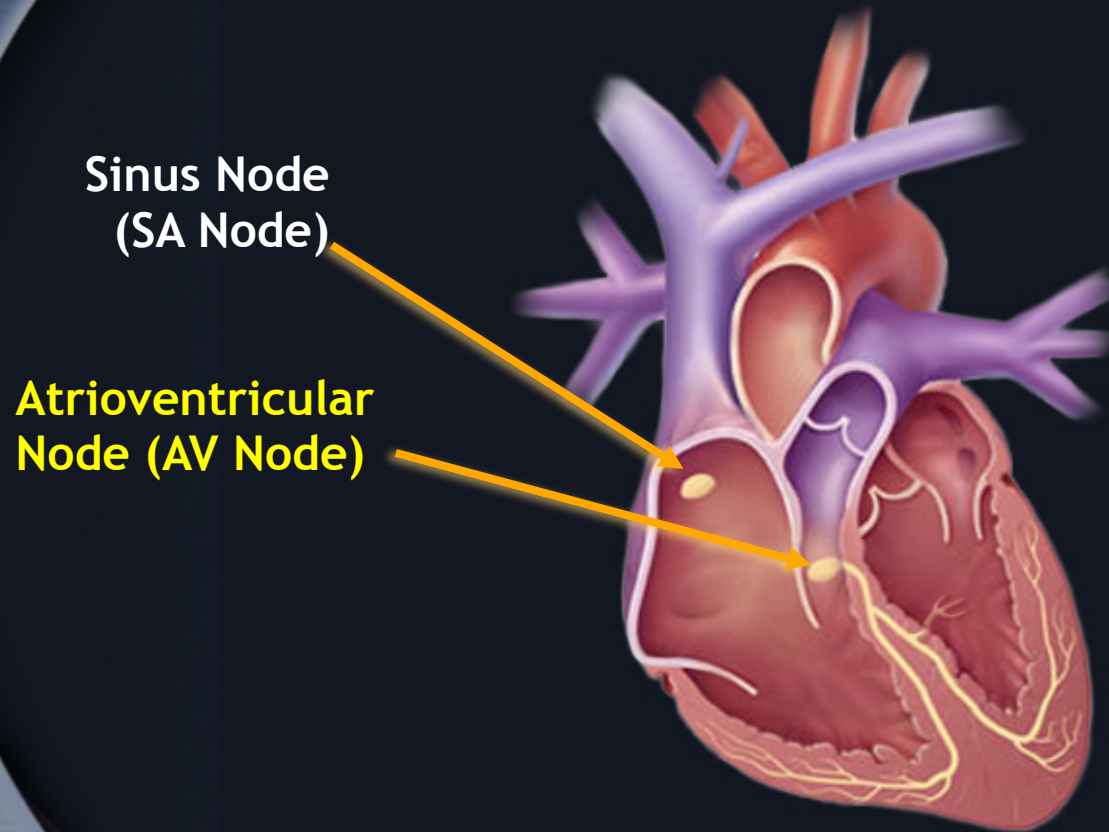

Sinus Node  
(SA Node)

Atrioventricular  
Node (AV Node)

## AV NODE

- Receives impulse from SA Node
- Delivers impulse to the His-Purkinje System
- 40-60 BPM if SA Node fails to deliver an impulse



# Heart Beat Anatomy



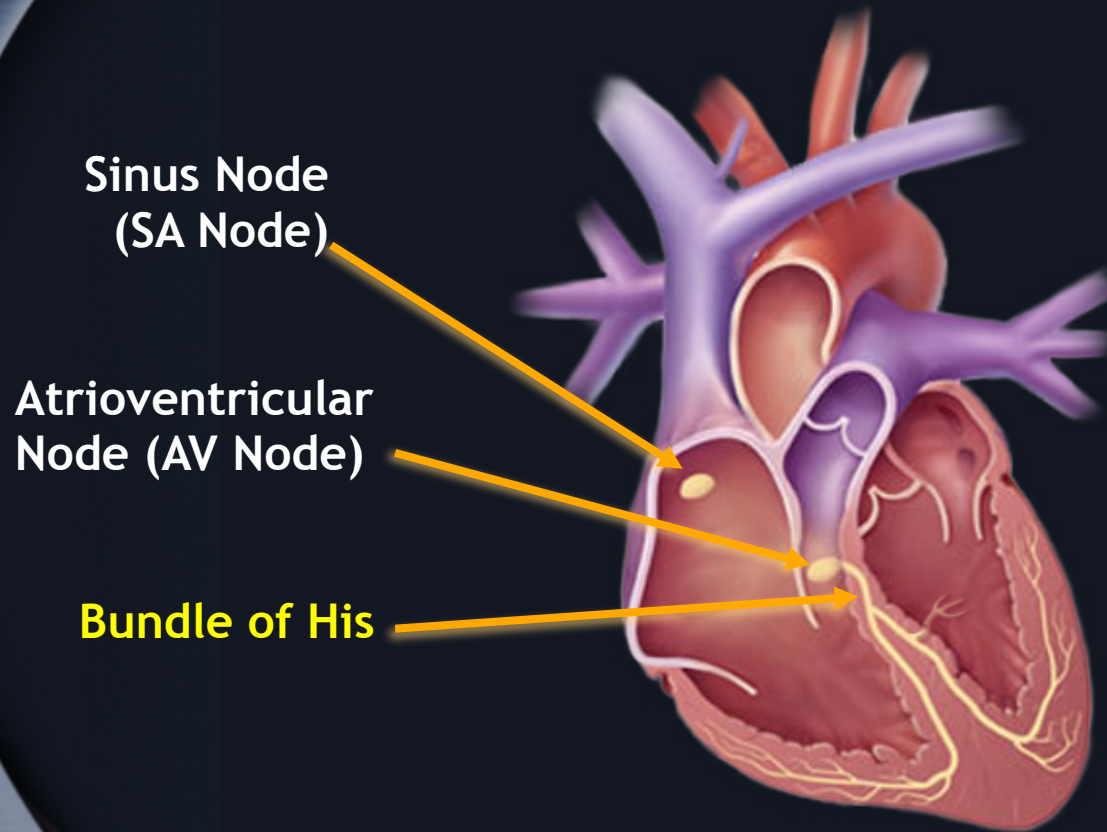

## BUNDLE OF HIS

- Begins conduction to the Ventricles
- AV Junctional Tissue: 40-60 BPM

# Heart Beat Anatomy



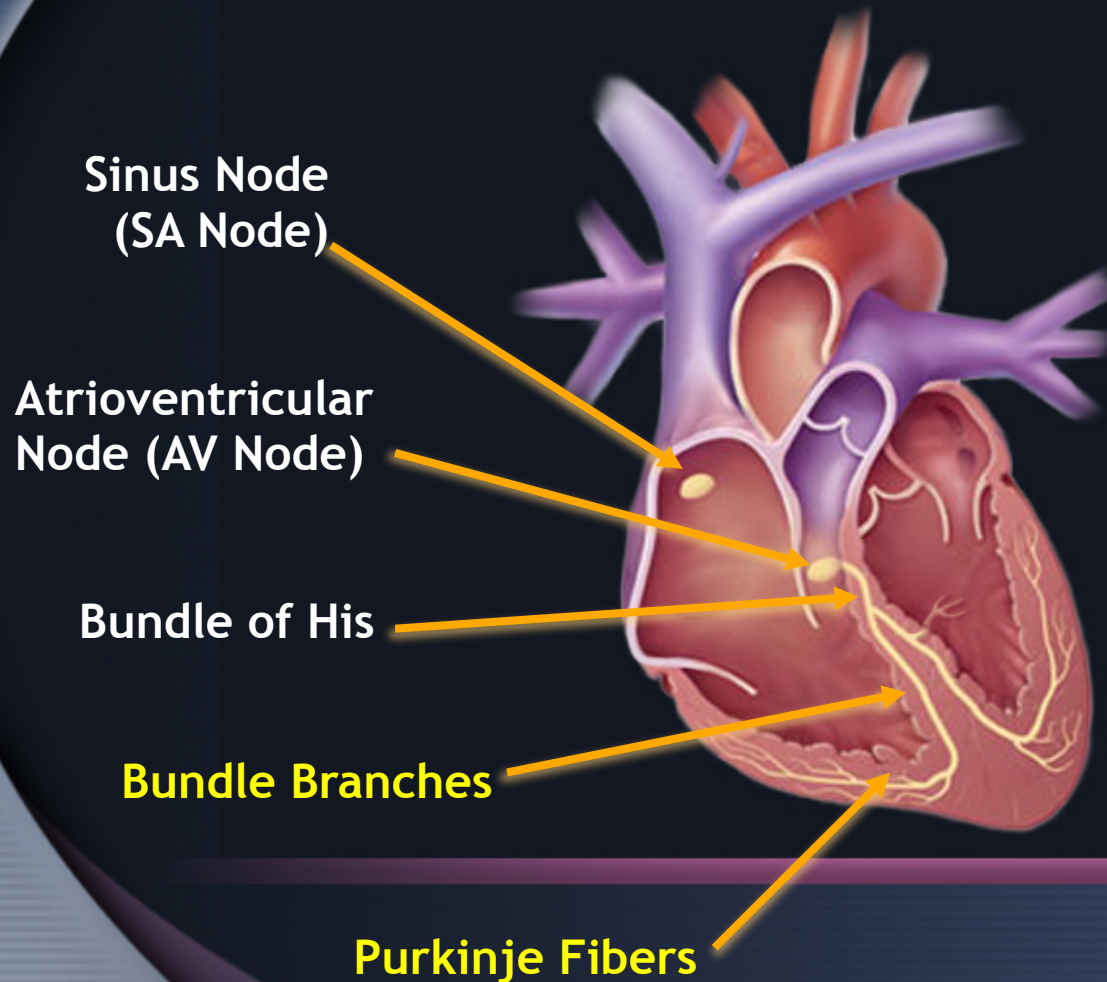

## THE PURKINJE NETWORK

- Bundle Branches
- Purkinje Fibers
- Moves the impulse through the ventricles for contraction
- Provides 'Escape Rhythm' : 20-40 BPM



# Normal Sinus Rhythm

✱ *Animation*



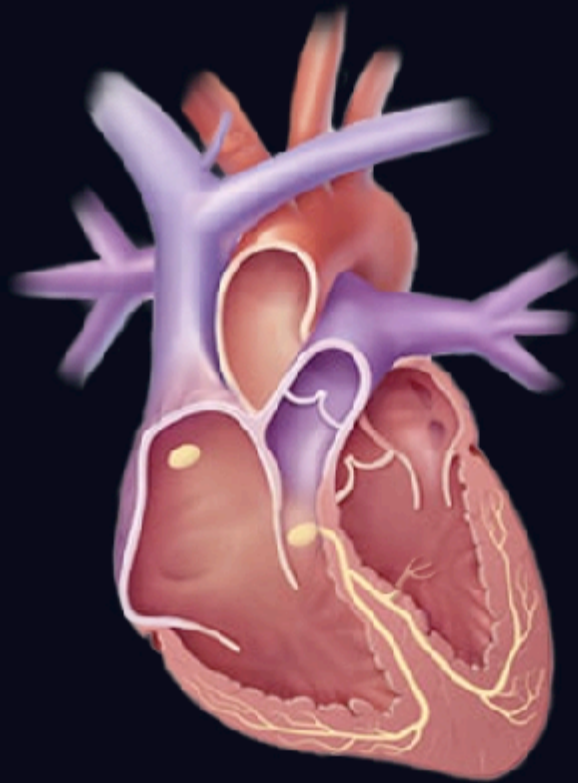

EKG



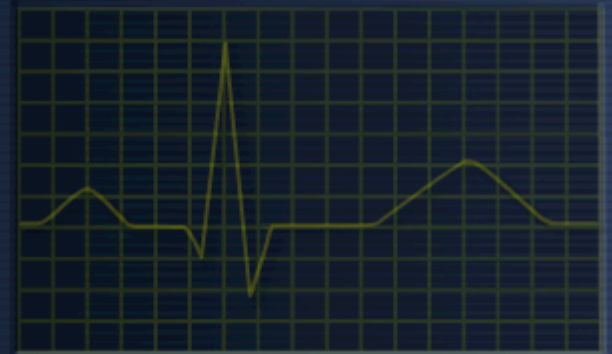

# Impulse Formation In SA Node

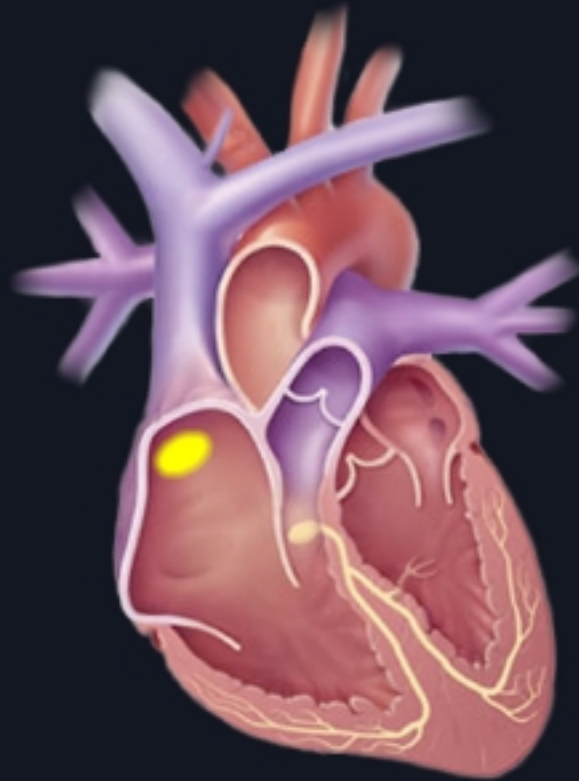

EKG

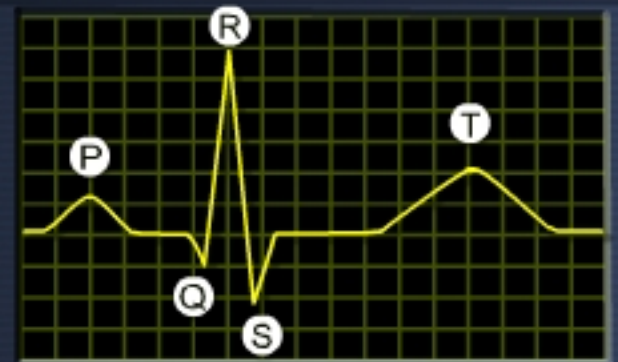

# Atrial Depolarization



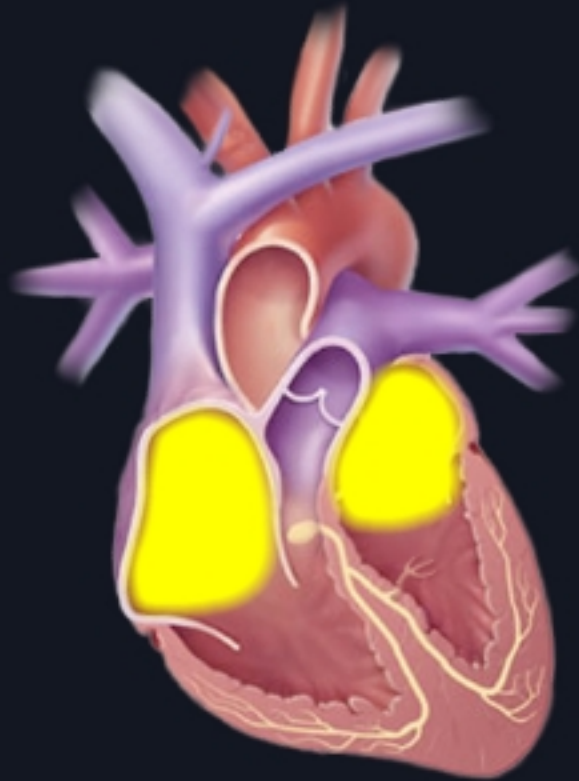

EKG



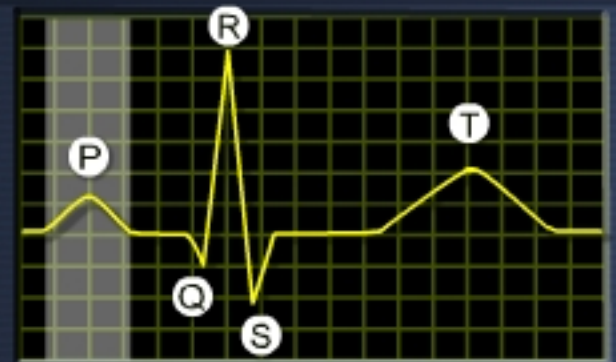

# Delay At AV Node

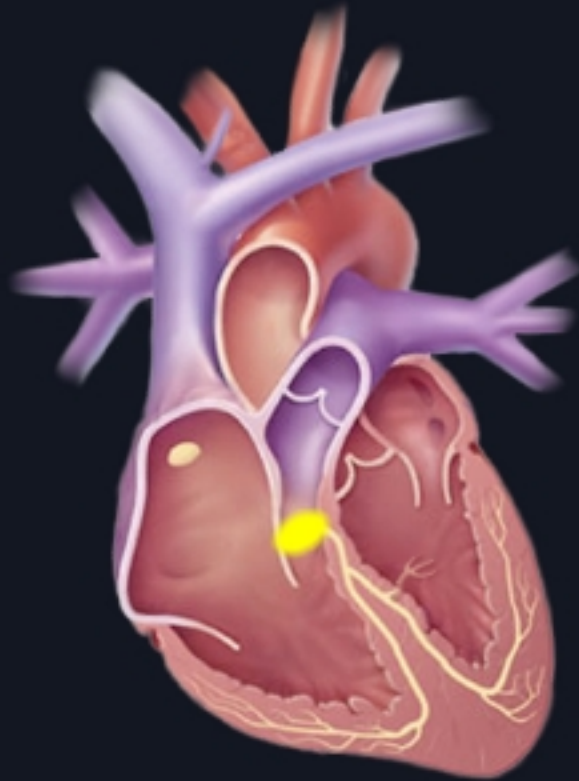

EKG

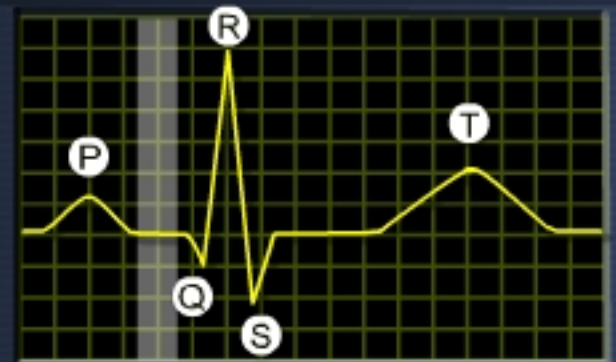

# Conduction Through Bundle Branches



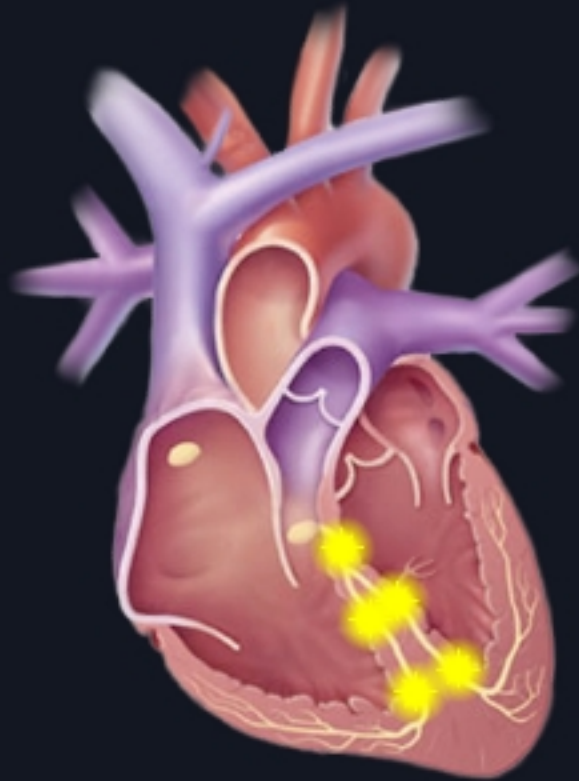

EKG



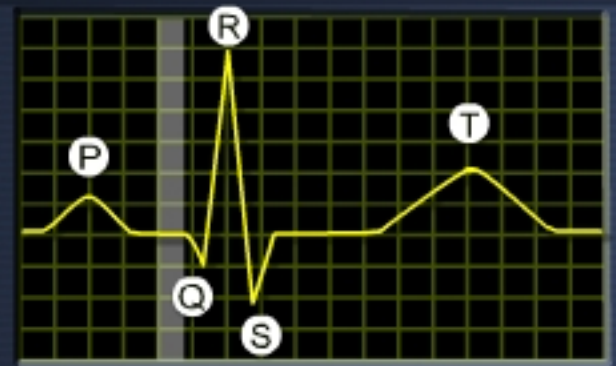

# Conduction Through Purkinje Fibers



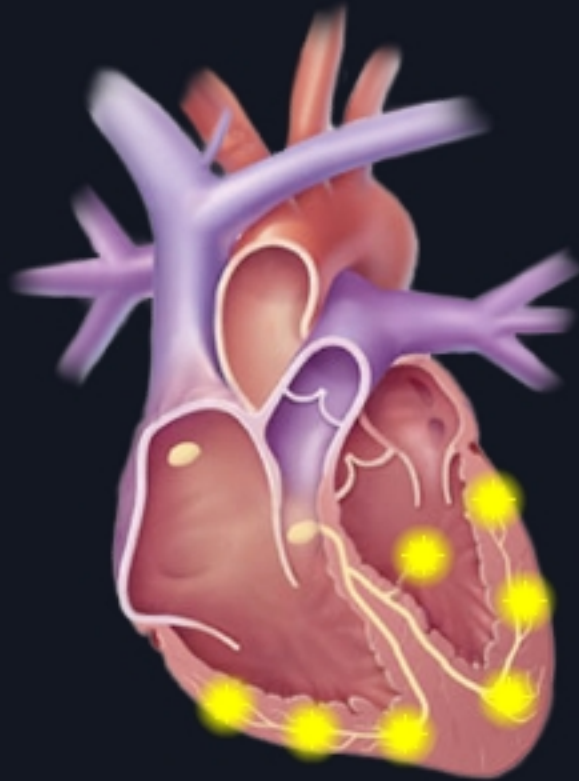

EKG



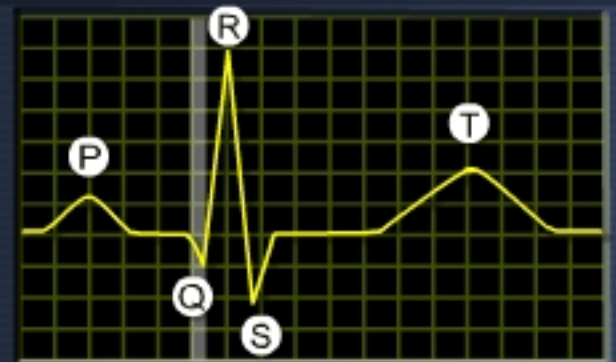

# Ventricular Depolarization



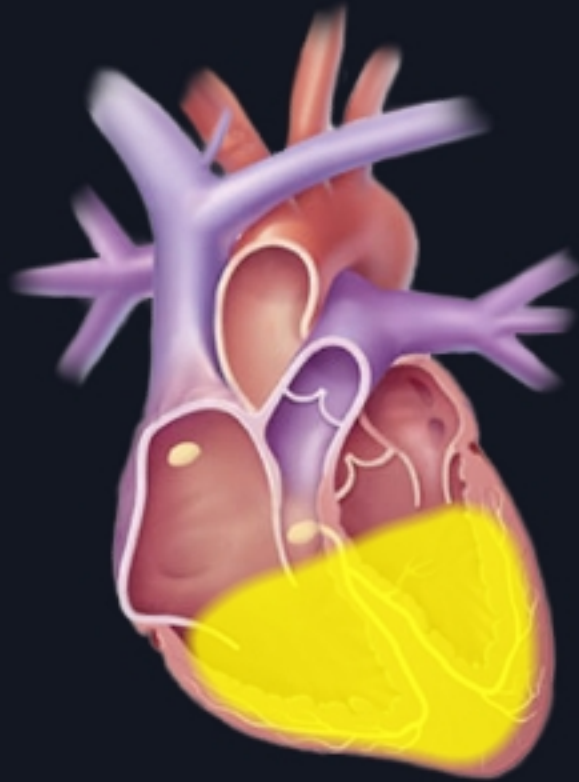

EKG

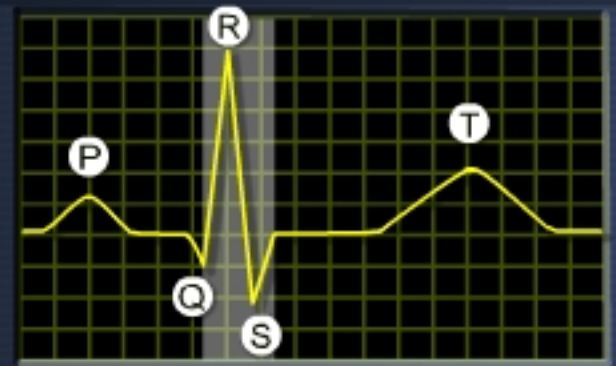

# Plateau Phase of Repolarization



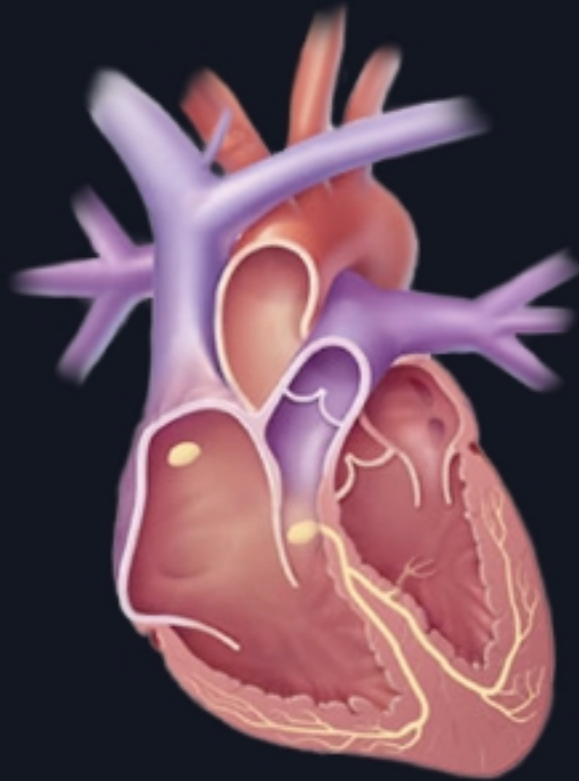

EKG



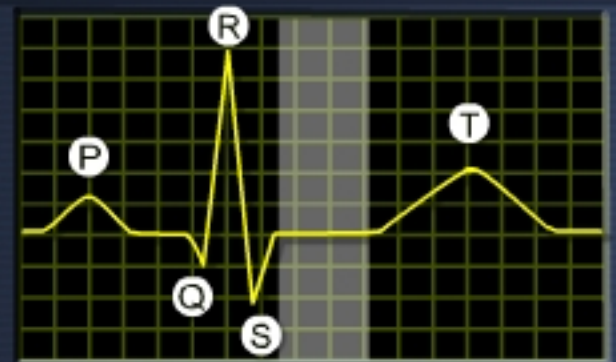

# Final Rapid (Phase 3) Repolarization



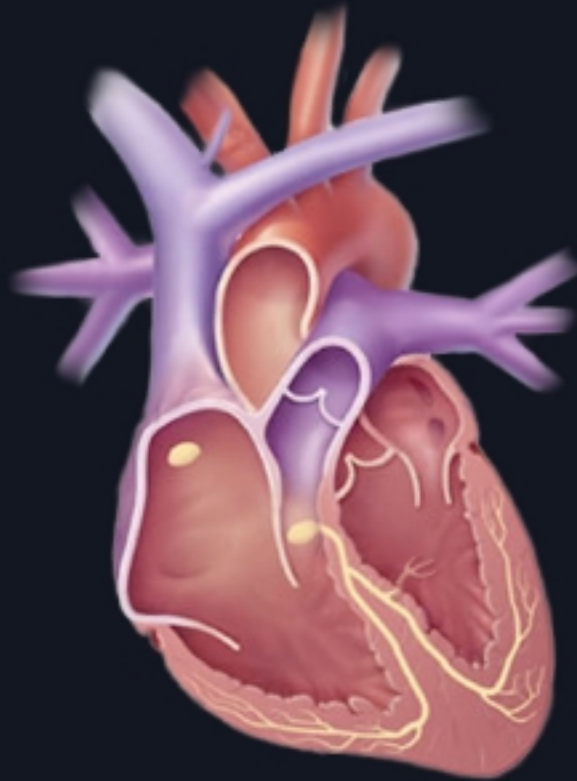

EKG

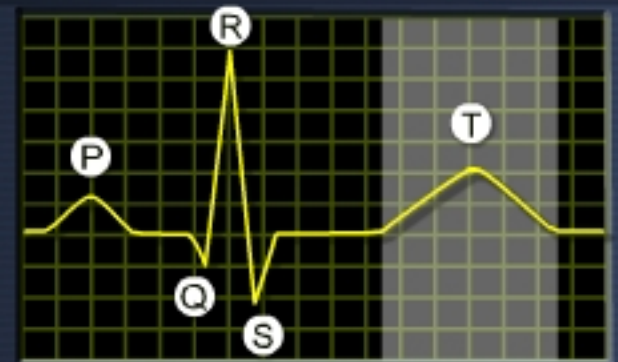

# Normal EKG Activation





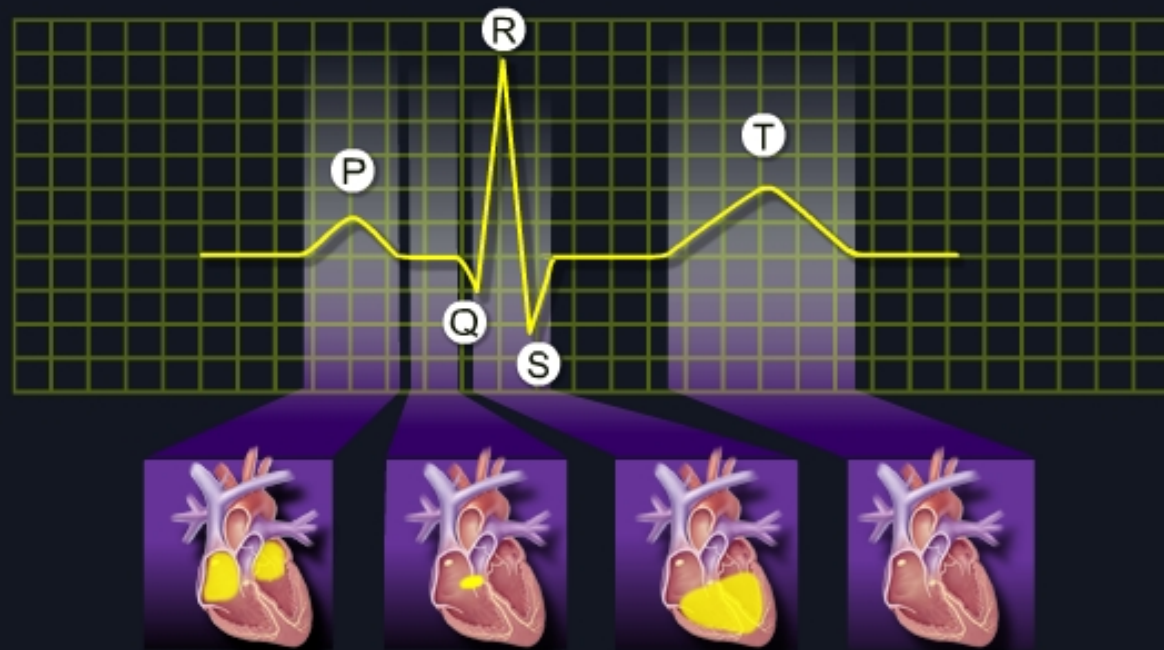

# Reading EKGs



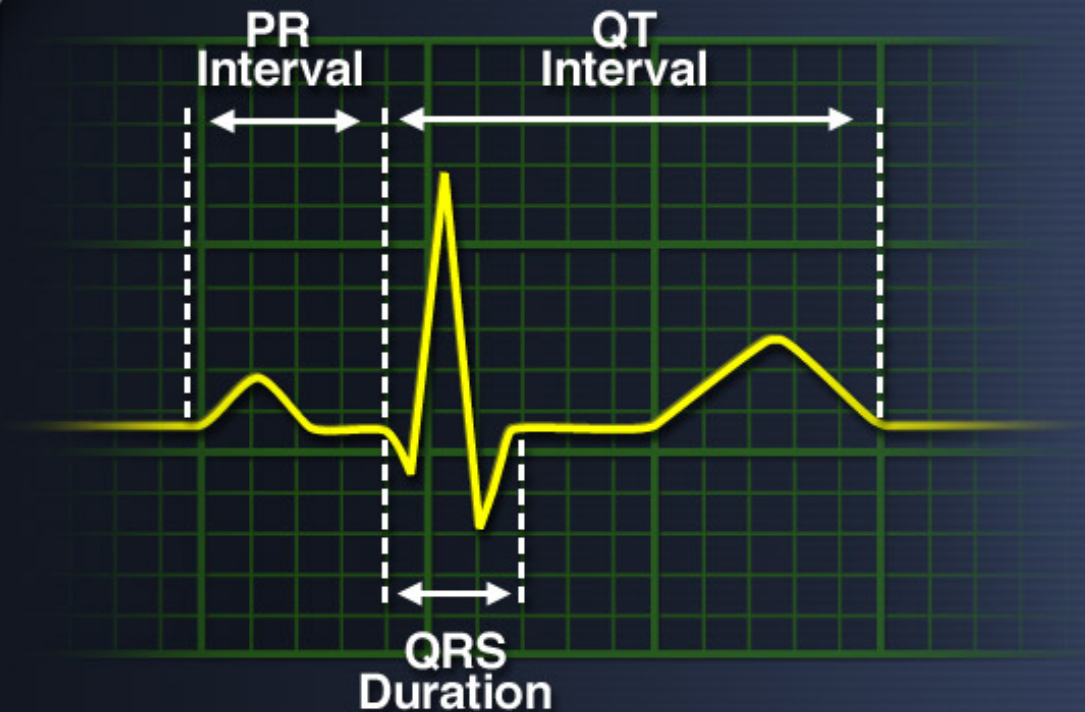

## Intervals and Timing

Normal Ranges  
in Milliseconds:

- PR Interval .12 - .20 sec
- QRS Complex < .12 sec
- QT Interval .36 - .44 sec

# Reading EKG Squares

## Intervals and Timing

Each square = .04 sec

Each interval = .20 sec



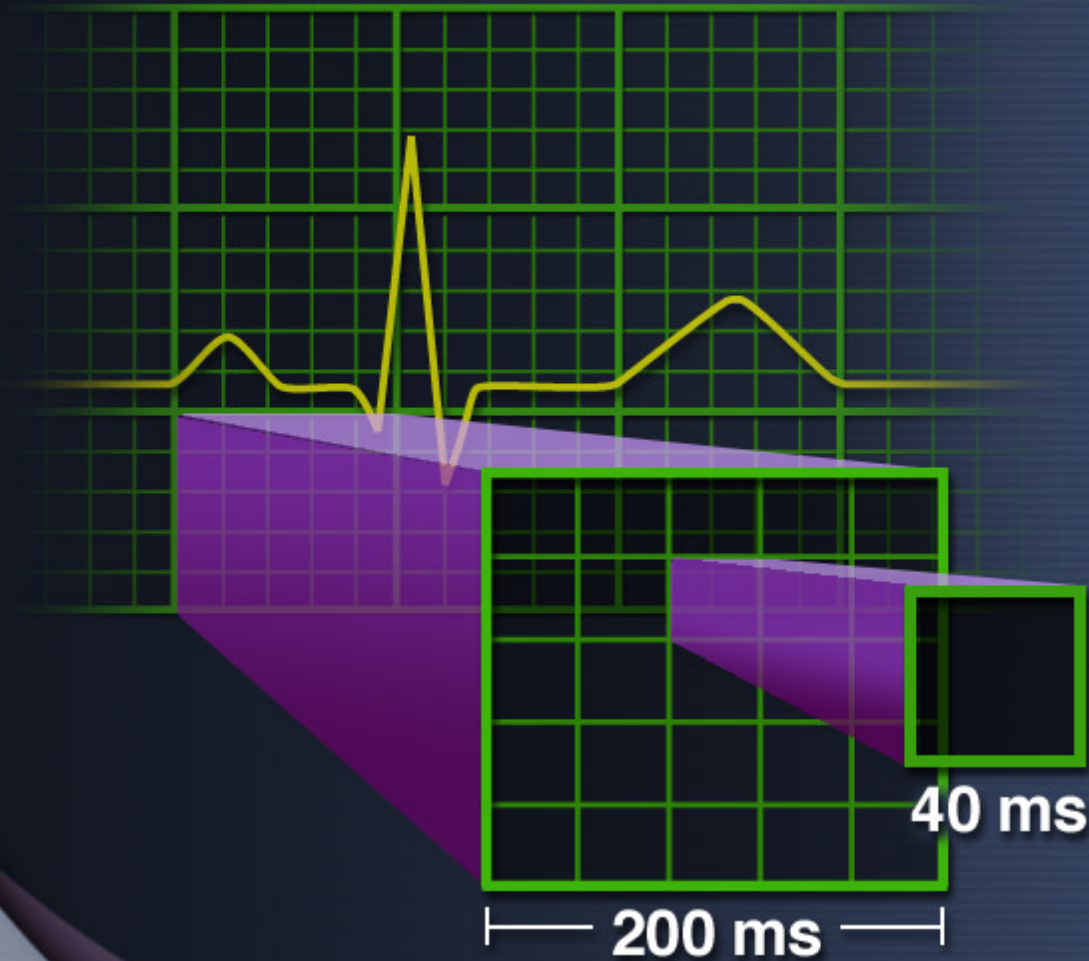

## The Five-Step Approach

- This five-step approach, in order of application, includes analysis of the following

**Step 1: Heart rate**

**Step 2: Heart rhythm**

**Step 3: P wave**

**Step 4: PR interval**

**Step 5: QRS complex**



- **6 Second Method**

- Count the number of QRS complexes in a six second strip and multiply x 10

- **R to R Method**

- The number of large boxes between two R waves and divide into 300
- The number of small boxes between two R Waves and divide into 1500

Question?



How do we measure heart rate?



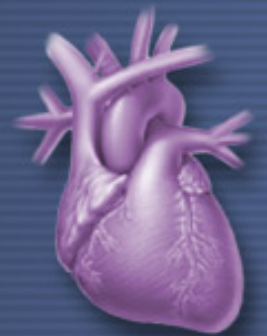

**BPM**  
**(Beats Per Minute)**

- SA node discharges impulses at a rate of 60-100 times per minute
- **Bradycardia**
  - Heart rate less than 60 bpm
- **Tachycardia**
  - Heart rate greater than 100



## Regular Rhythm

- Measure the intervals between P to P waves or R to R waves



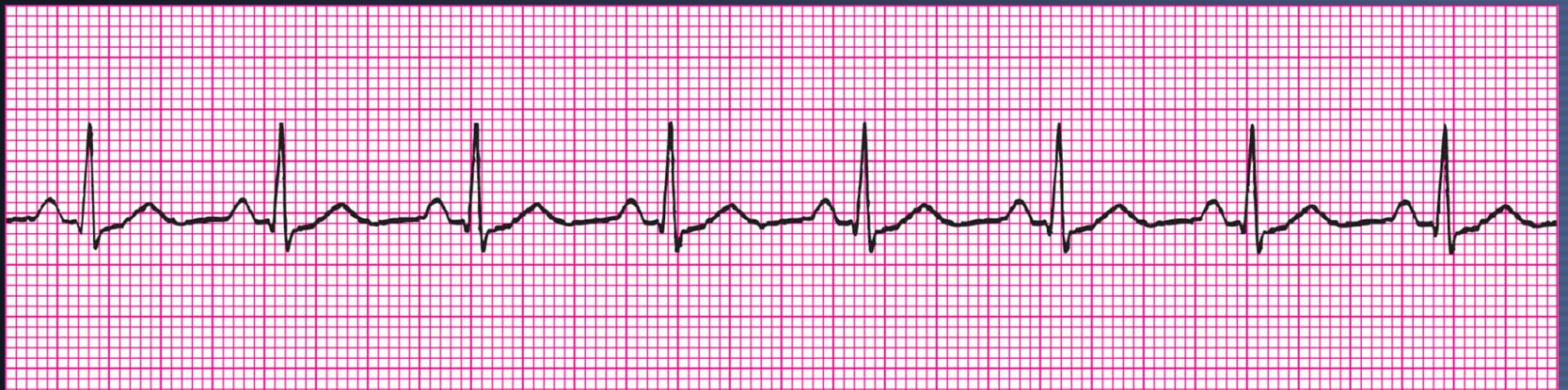

- P wave is produced when the right and left atria depolarize
- **First deviation from the isoelectric line**
- **Should be rounded and upright**
- P wave is SA node pacing or firing at regular intervals
- This pattern is referred to as a **sinus** rhythm



## P Wave: Five Questions to Ask

**Step 1: Are P waves present?**

Step 2: Are P waves occurring regularly?

**Step 3: Is there one P wave present for each QRS complex present?**

Step 4: Are the P waves smooth, rounded, and upright in appearance, or are they inverted?

**Step 5: Do all P waves look similar**



# The PR Interval

- Measures the time interval from the onset of atrial contraction to onset of ventricular contraction
- **Measured from onset of P wave to the onset of the QRS complex**
- Normal interval is 0.12-0.20 seconds (3-5 small squares)



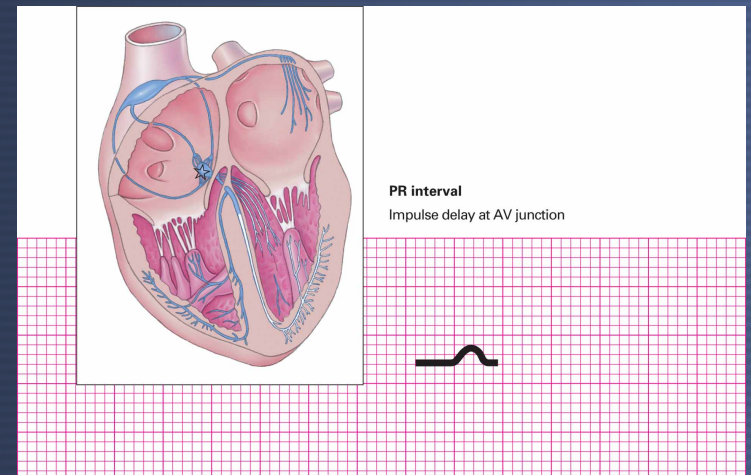

# The QRS Complex

- Represents depolarization or contraction of the ventricles
  - **Q wave**
    - First negative or downward deflection of this large complex
  - **R wave**
    - First upward or positive deflection following the P wave (tallest waveform)
  - **S wave**
    - The sharp, negative, or downward deflection that follows the R wave





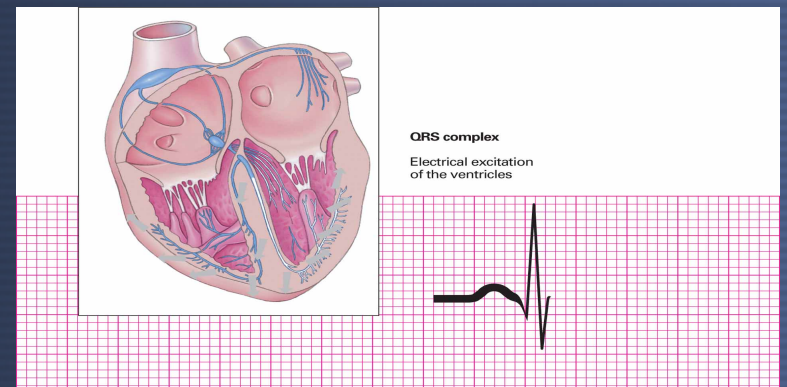

## QRS Complex: 3 Questions to Ask

1. Are QRS intervals greater than 0.12 seconds (wide)?
2. Are QRS intervals less than 0.12 seconds (narrow)?
3. Are the QRS complexes similar in appearance across the EKG strip?



## PR Interval: 3 Questions to Ask

1. Are PR intervals greater than 0.20 seconds?
2. **Are PR intervals less than 0.12 seconds?**
3. Are the PR intervals constant across the EKG strip?

Question?



**Where does the SA Node get its energy?**

# Automaticity

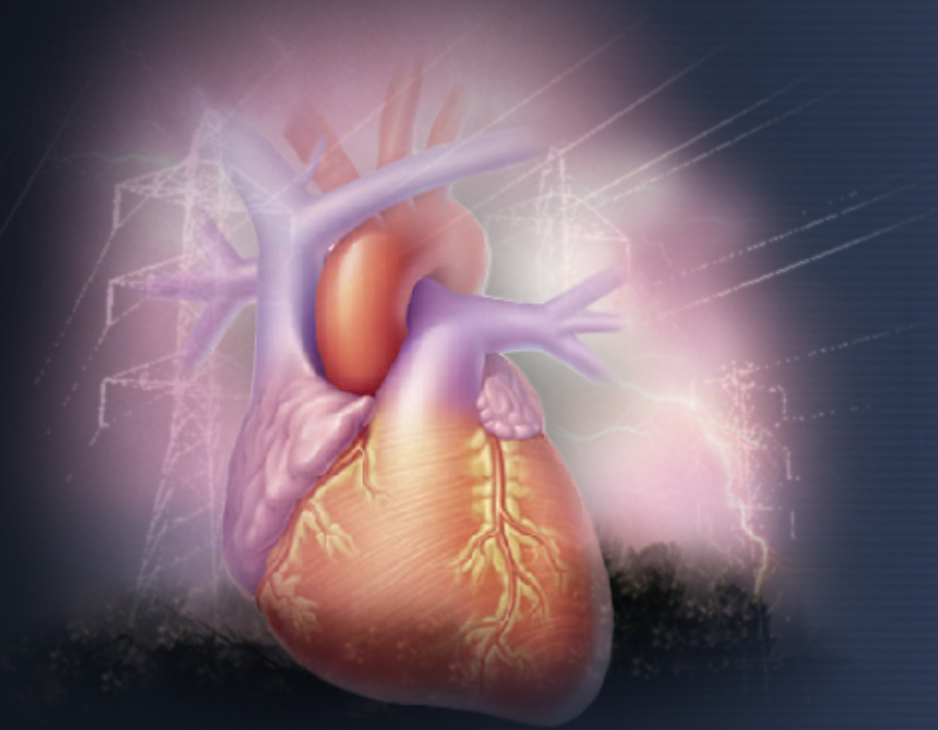

Cardiac Cells have  
**AUTOMATICITY!**



# Automaticity

## Cardiac Cells



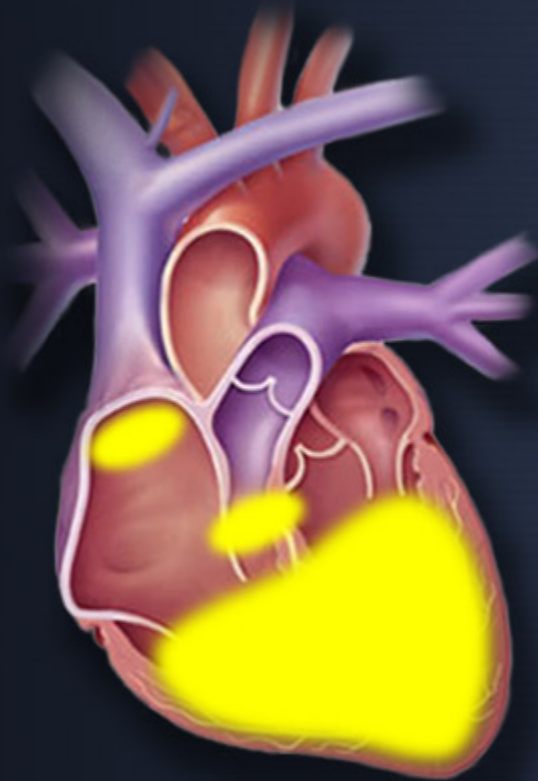

- Spontaneously depolarize
- Generally present in:
  - Upper (SA Node)
    - 60-100 BPM
  - Middle (AV Junction)
    - 40-60 BPM
  - Lower (Purkinje Network)
    - 20-40 BPM

## Automaticity

Once a pacemaker cell initiates an impulse, its neighboring cells follow suit - like dominos!



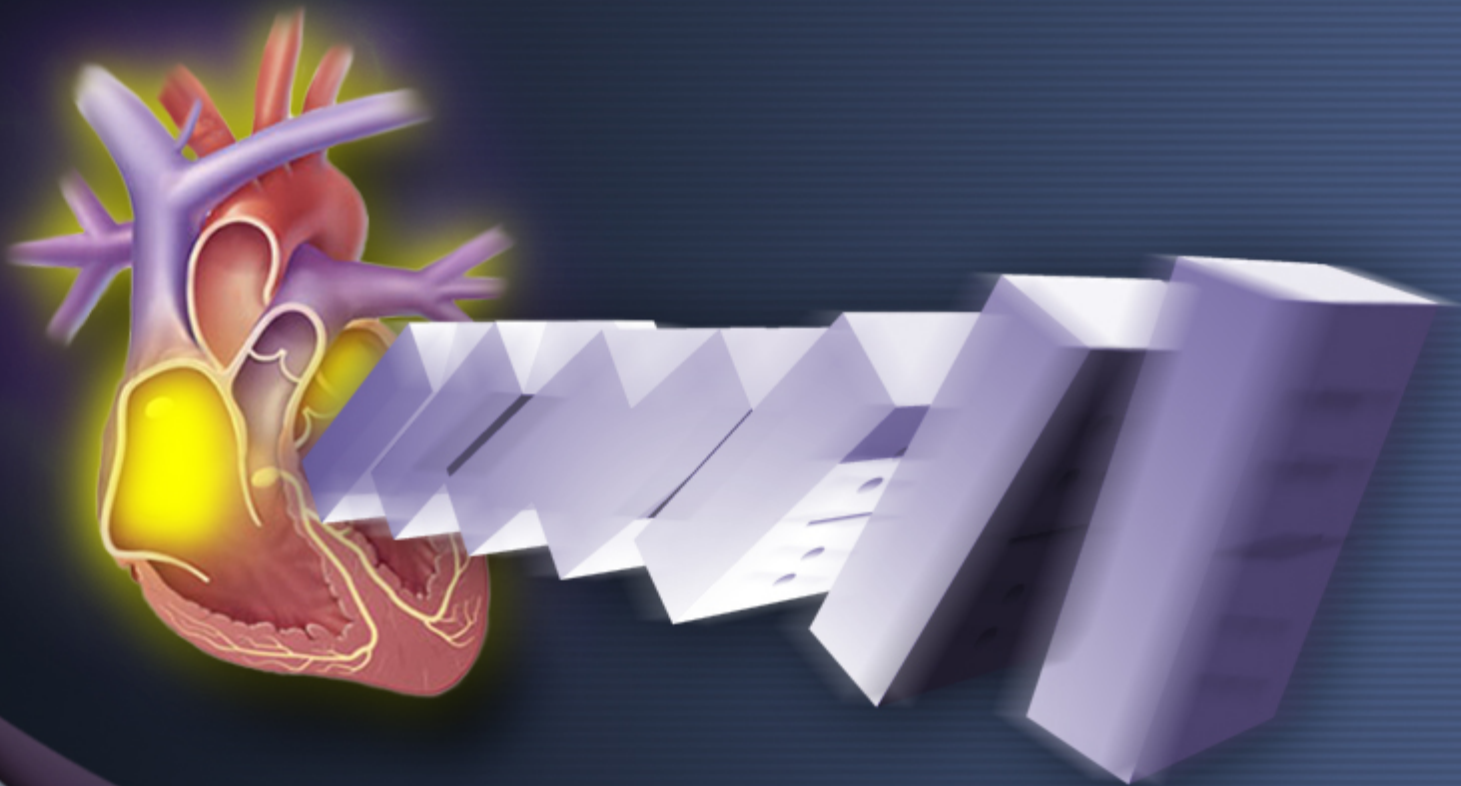

Question?



What Triggers the First Cell?

Na and Ca influx



## Question?



Now that we understand impulse formation and normal heart function, let's think...

What can possibly go wrong?

- **Adrenergic**

- Sympathetic nerve fibers that use epinephrine or epinephrine-like substances as neurotransmitters

- **Cholinergic**

- Parasympathetic nerve fibers that use acetylcholine as neurotransmitter

# RHYTHM CLASSIFICATIONS

The background of the slide features a medical illustration of a human torso from the neck down to the waist. The heart is centrally located and highlighted with a bright, glowing red light. The lungs and major blood vessels are visible in a semi-transparent, purple-hued style. Overlaid on the illustration are two ECG (heart rate) lines. One line, in red, is positioned above the text 'RHYTHM CLASSIFICATIONS'. The other line, in yellow, is positioned below the text and extends across the lower portion of the torso. The entire scene is set against a dark blue background with a subtle grid pattern.



# Classifications

- Fast
- Slow
- Normal
- “No”



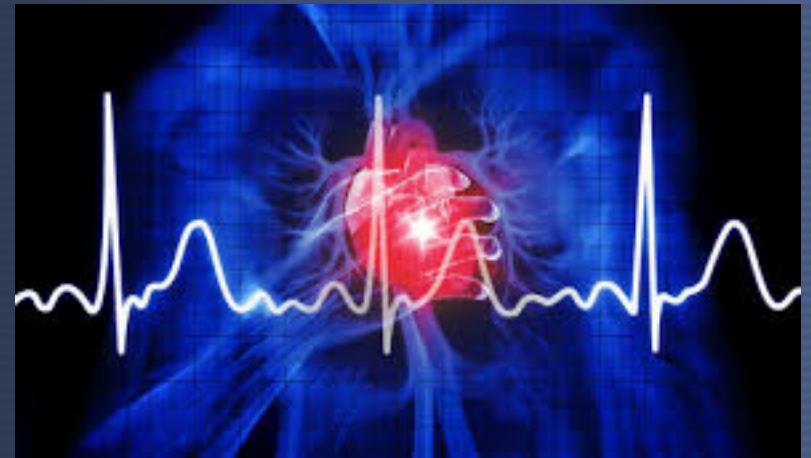

A medical illustration of a human torso from the neck down to the waist, rendered in a semi-transparent, purple-tinted style. The heart is centrally located and glows with a bright white light. Two ECG (heart rate) lines are overlaid on the image: a red line on the left side and a green line on the right side. The background is a dark blue gradient with a subtle grid pattern.

# **RHYTHM DISORDERS**

## **Tachyarrhythmias**

# Tachyrhythms

- Sinus Tach
- V-Tach
- SVT
- Junctional Tach
- A-Fib with RVR
- MAT





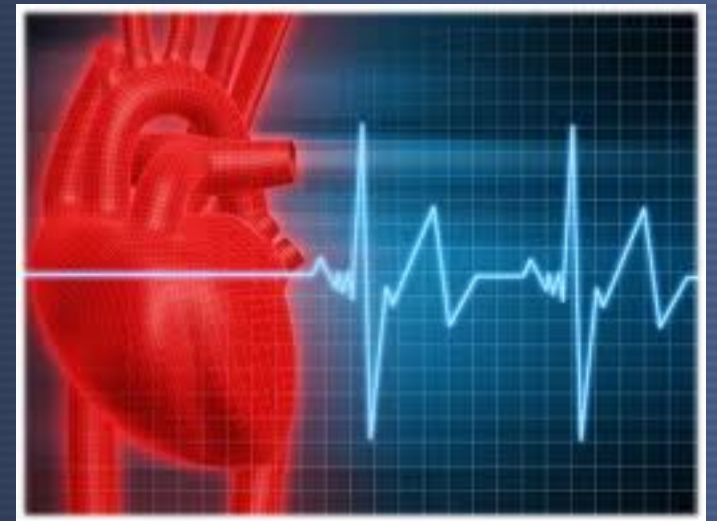

The background features a medical illustration of a human torso from the neck down to the waist, rendered in a semi-transparent, purple-tinted style. The heart is centrally located and highlighted with a bright, glowing white light. Overlaid on the illustration are two ECG (heart rate) lines: a red line on the left and a green line on the right, both showing irregular waveforms. The entire scene is set against a dark blue background with a subtle grid pattern.

# **RHYTHM DISORDERS**

## **Bradyarrhythmias**

# Bradyrhythms

- Sinus Brady
- Junctional
- 2<sup>nd</sup> degree Type II
- 3<sup>rd</sup> degree HB



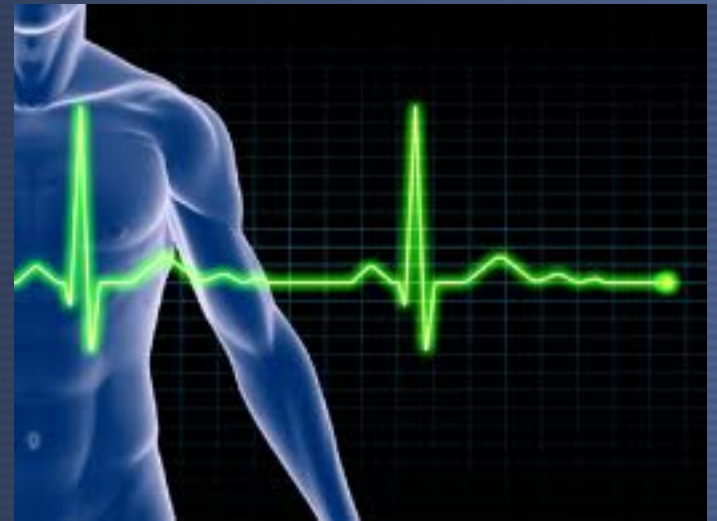

# **RHYTHM DISORDERS**

A medical illustration of a human torso from the neck down to the waist, rendered in a semi-transparent, purple-tinted style. The heart is centrally located and highlighted with a bright, glowing white and pink light. Two ECG (heart rate) lines are overlaid on the image: a red line on the left side and a green line on the right side. The background is a dark blue gradient with a subtle grid pattern.

**Normal**



## Normal Rhythms

- Sinus Rhythm
- Accelerated Junctional
- A-Fib
- A-Flutter
- 1<sup>st</sup> degree HB
- 2<sup>nd</sup> degree type I HB



# RHYTHM DISORDERS

A medical illustration of a human torso from the neck down to the waist, rendered in a semi-transparent, purple-tinted style. The heart is centrally located and highlighted with a bright, glowing white and pink light. Two ECG (heart rate) lines are overlaid on the image: a red line on the left side and a green line on the right side. The background is a dark blue gradient with a subtle grid pattern.

“No”

## NO Rhythms

- V-Fib
- Pulseless V-Tach
- PEA
- Asystole
- IVR
- PAC
- PJC
- PVC



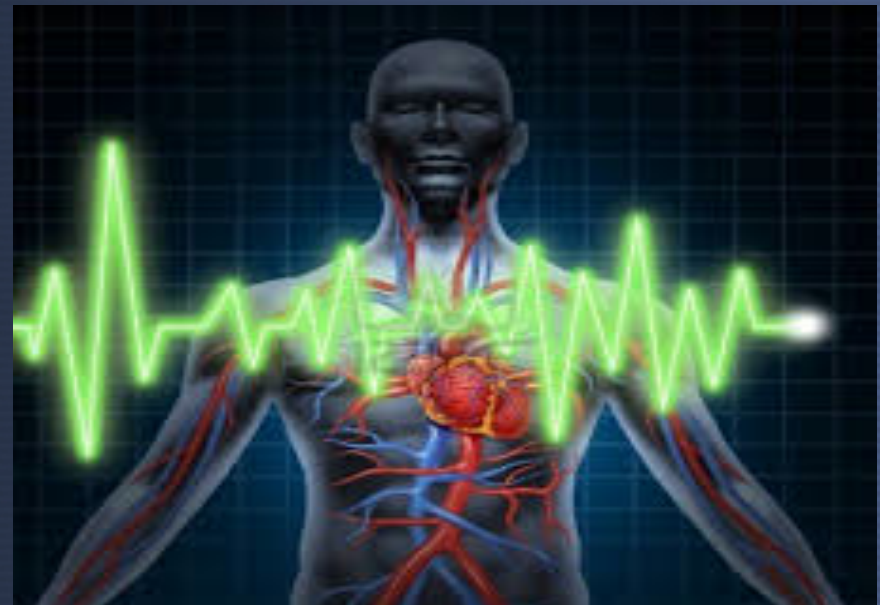

# Treatment



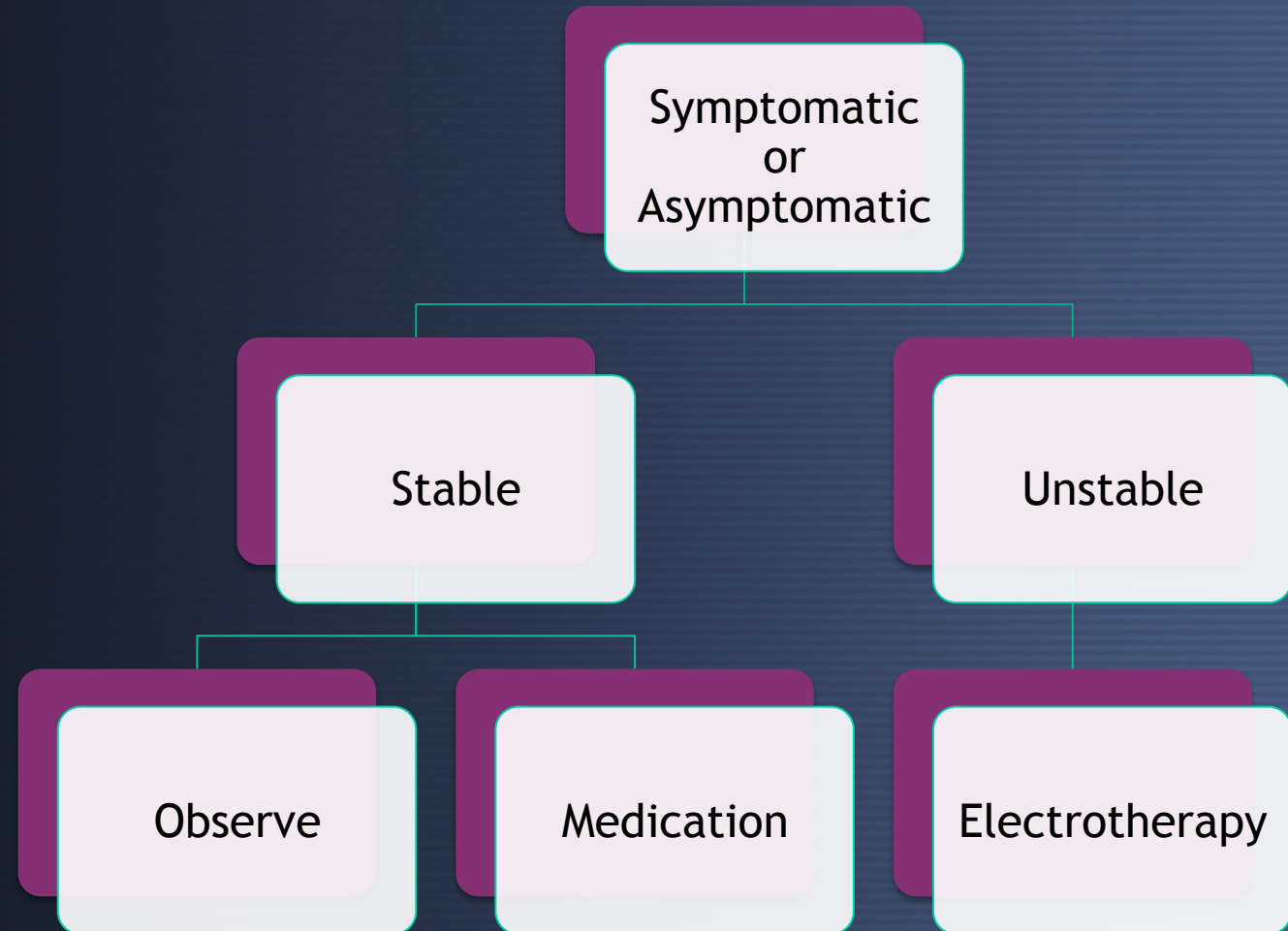

## Case 1

You respond to a 46 year-old female complaining of her “heart racing”. Skin is pale, cool and dry. VS: A&O x 4, RR 24, HR 170, BP 104/60. EKG reveals:





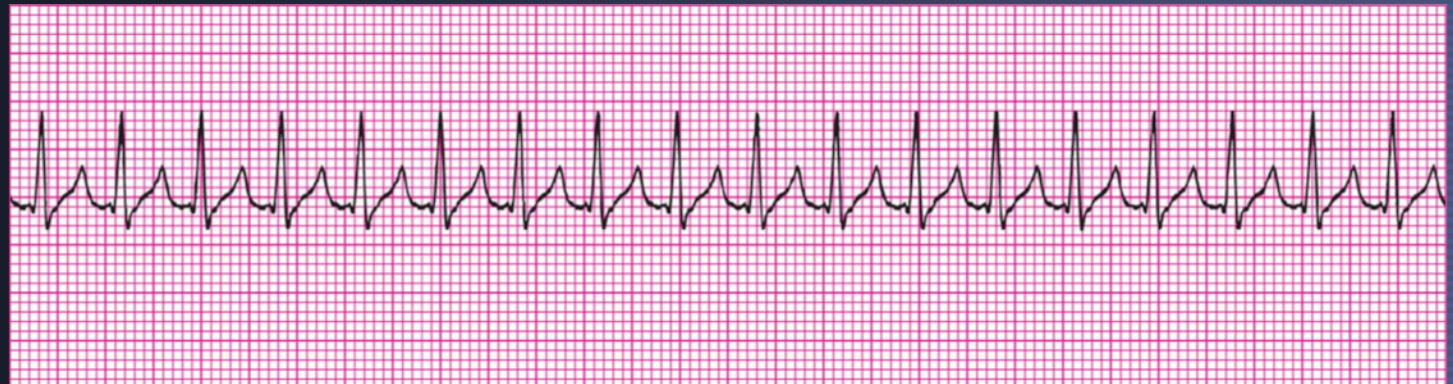

## Identify the Rhythm

- Fast, Slow, Normal or No?
- Is there a P wave present?
- Regular or Irregular?
- QRS wide or narrow?
- Sinus Tach
- V-Tach
- SVT
- Junctional Tach
- A-Fib with RVR
- MAT





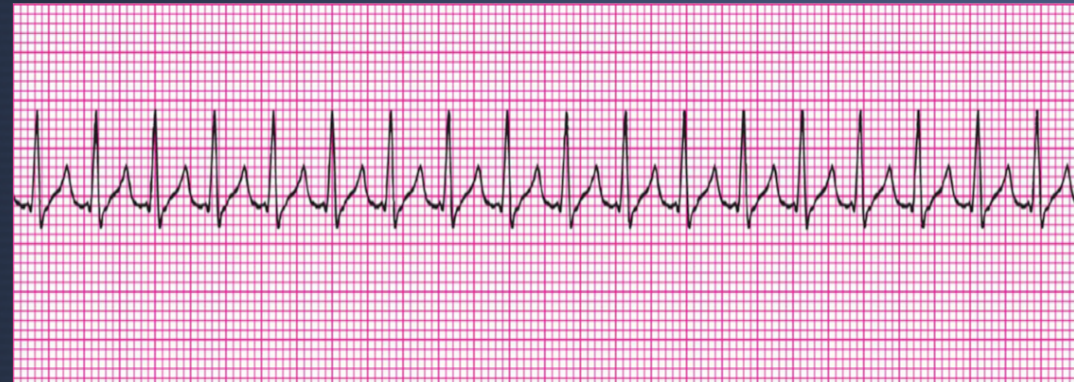

# Treatment





# SVT Treatment

- Stable
  - Vagal
  - Adenosine
- Unstable
  - Synchronized Cardioversion



You respond to a 66 year-old male complaining of weakness. Skin is pale, cool and diaphoretetic. VS: A&O x 2, RR 28, HR 38, BP 70/30. EKG reveals:



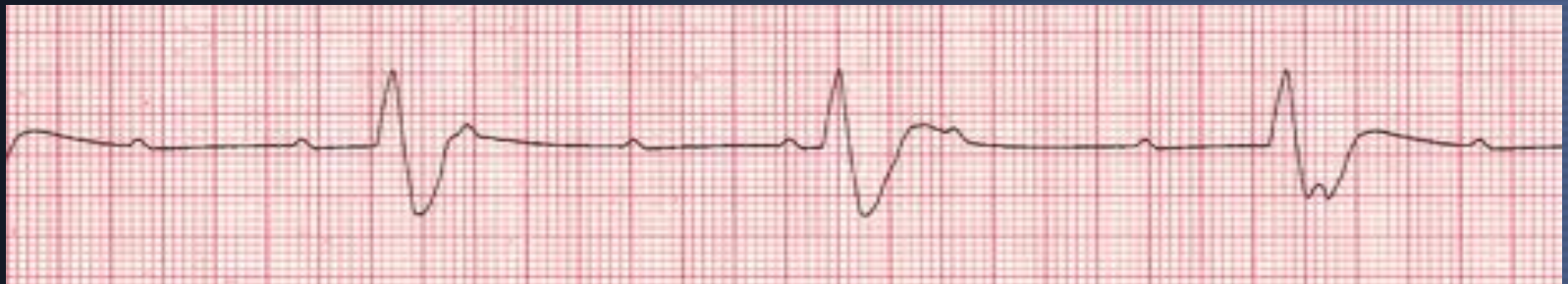

## Identify the Rhythm

- Fast, Slow, Normal or No?
- Is there a P wave present?
- PR interval?
- Regular or Irregular?
- QRS wide or narrow?
- Sinus Brady
- Junctional
- 2<sup>nd</sup> degree Type II
- 3<sup>rd</sup> degree HB



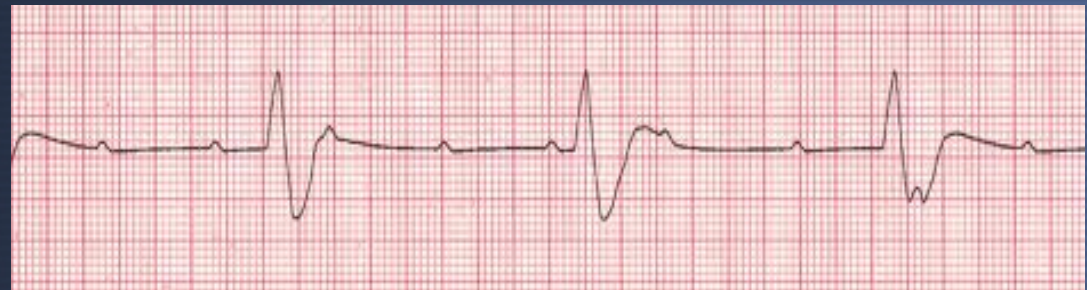

# Treatment



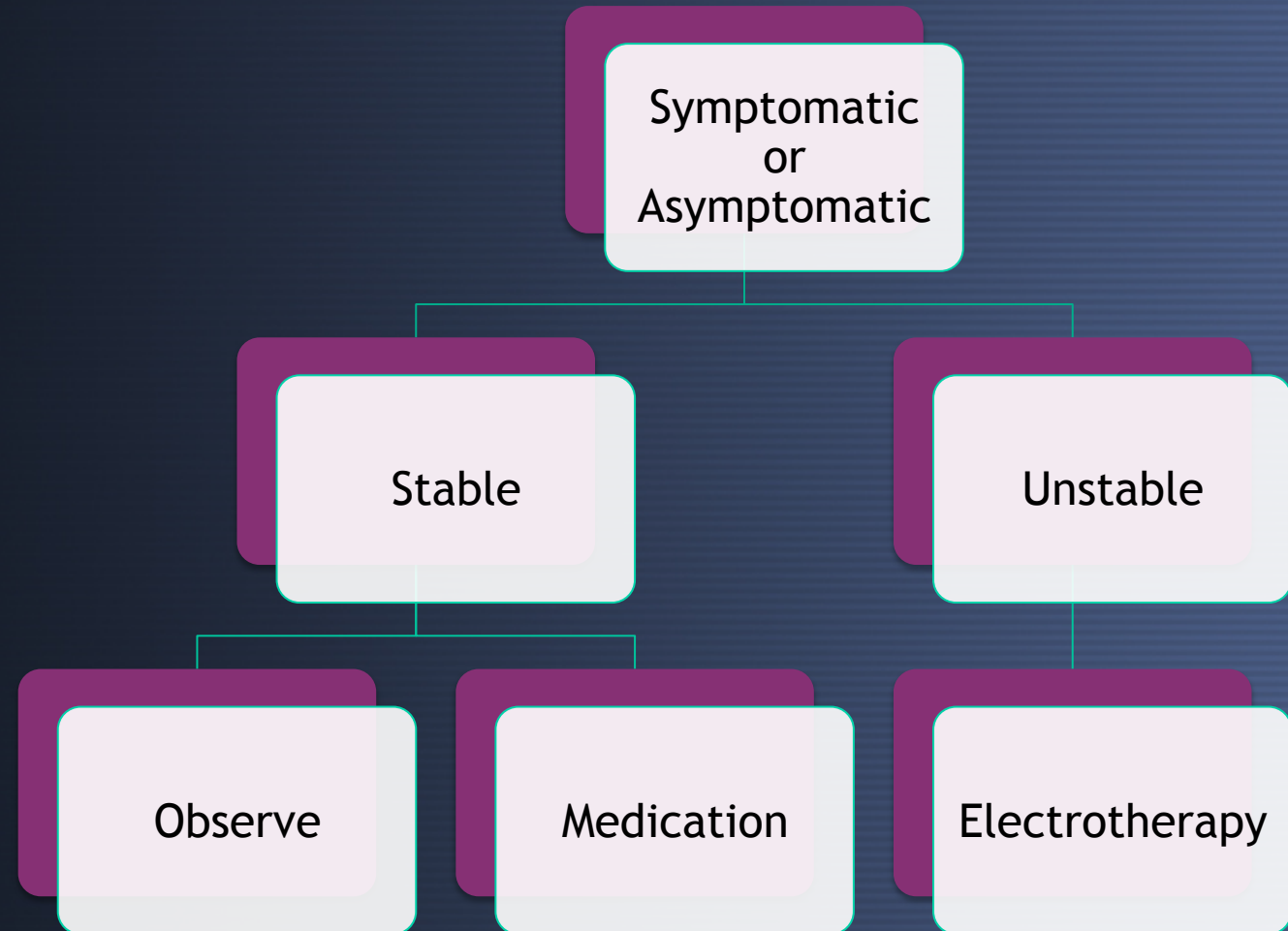

- Stable
  - Atropine? Cause?
- Unstable
  - PACE or face the END
    - Pacing
      - Sedation?
      - Atropine?
    - Pressors
      - Epinephrine
      - Norepi
      - Dopamine



You respond to a 26 year-old female ejected from a vehicle. Skin is pale, cool and moist. VS: Unresponsive, RR 0, No Pulse, BP UTO. EKG reveals:



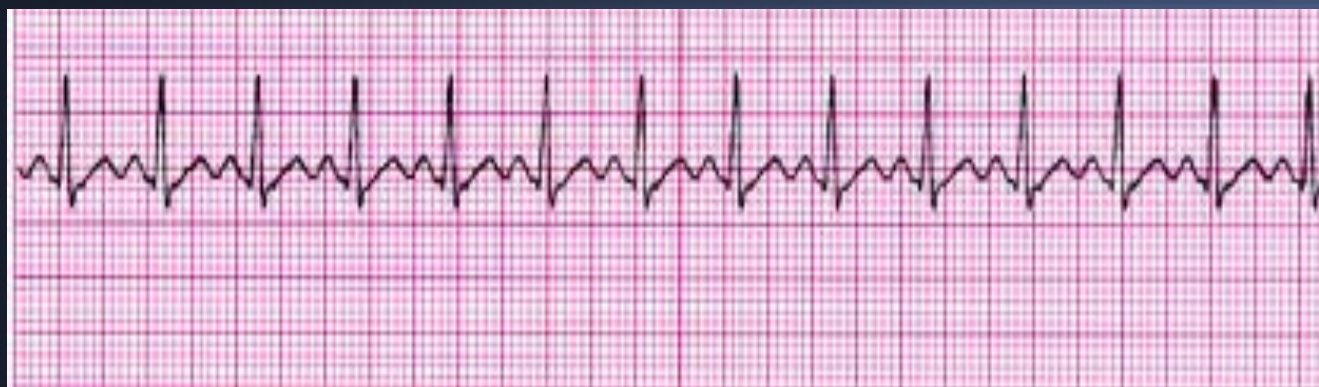

## Identify the Rhythm

- Fast, Slow, Normal or No?
- Is there a P wave present?
- Regular or Irregular?
- QRS wide or narrow?
- V-Fib
- Pulseless V-Tach
- PEA
- Asystole
- IVR





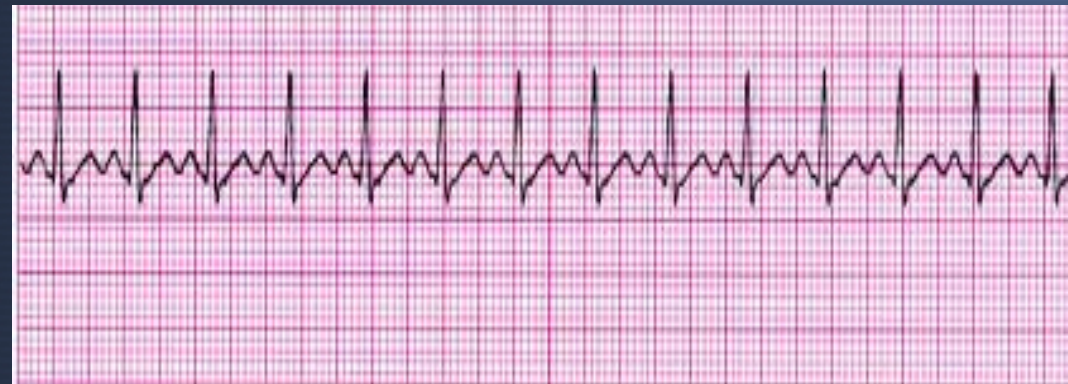

# Treatment







- Unstable

**P**erform good compressions

**E**pinephrine every 3-5 mins

**A**ssess the potential causes

H's and T's

PATCH-MI

Pills, P.E.

Acidosis

Tension Pneumo

Cardiac Tamponade

Hypoxia, Hypovolemia, Hypoglycemia,  
Hypo/Hyperkalemia, Hypothermia

MI

You respond to a 70 year-old male complaining of “an elephant on my chest”. Skin is pale, cool and dry. VS: A&O x 4, RR 24, HR 180, BP 104/60. EKG reveals:



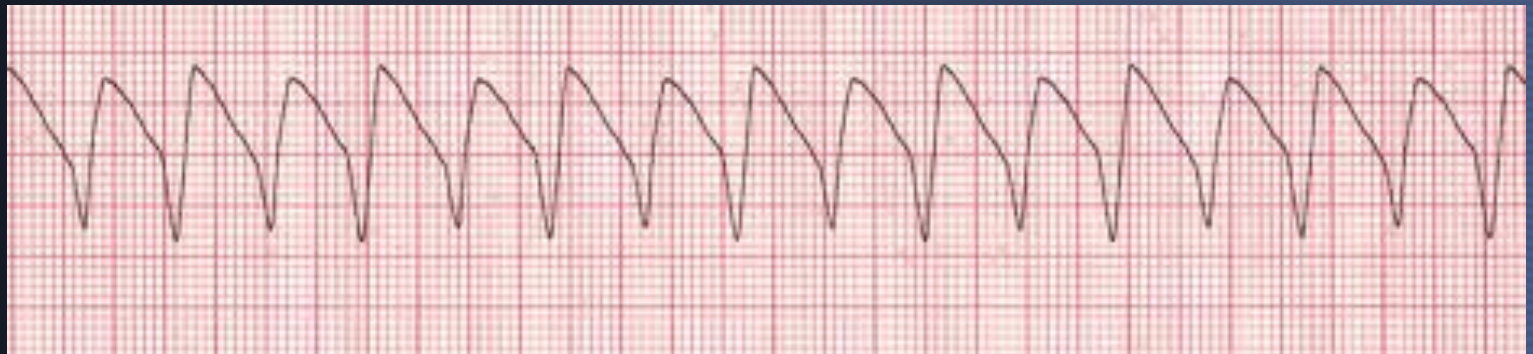

## Identify the Rhythm

- Fast, Slow, Normal or No?
- Is there a P wave present?
- Regular or Irregular?
- QRS wide or narrow?
- Sinus Tach
- V-Tach
- SVT
- Junctional Tach
- A-Fib with RVR
- MAT



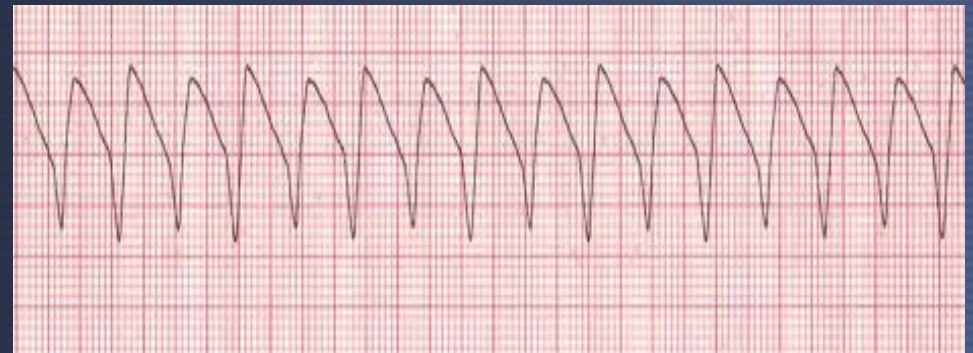

# Treatment





# SVT Treatment

- **Stable**
  - Adenosine?
  - Antidysrhythmic
- **Unstable**
  - Synchronized Cardioversion





- As you are drawing up the Adenosine, the patient becomes altered and BP is now 80/60. What do we do?
- The patient is cardioverted and you now see this on the monitor:



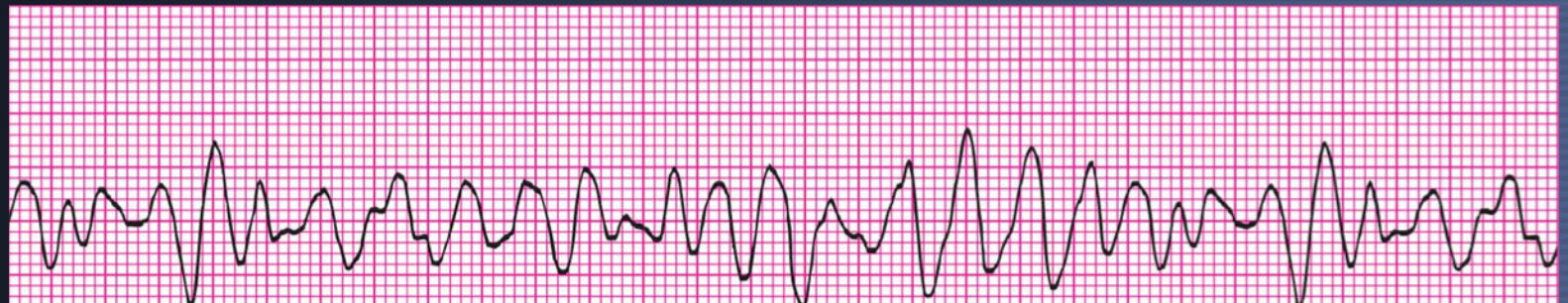

## Identify the Rhythm

- Fast, Slow, Normal or No?
- Is there a P wave present?
- Regular or Irregular?
- QRS wide or narrow?
- V-Fib
- Pulseless V-Tach
- PEA
- Asystole
- IVR





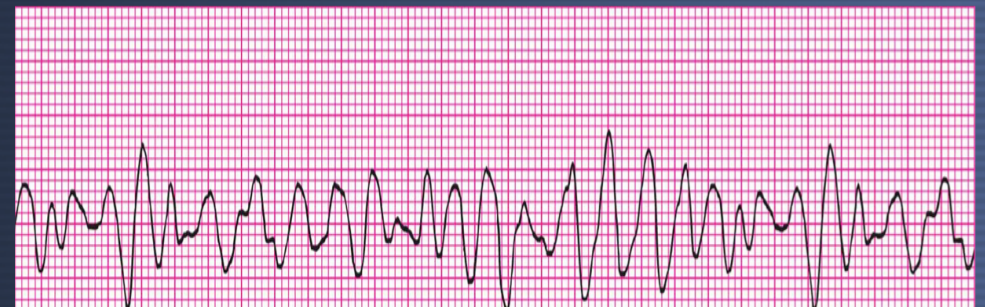

- Defib or CPR?
- Pt is defibrillated, so what's DA DEAL?

Deliver good compressions

Assess causes

Defib at 200 Joules every 2 mins

Epi 1:10,000, 1 mg every 3-5 mins

Amiodarone 300mg OR

Lidocaine 1-1.5mg/kg



- After delivering the second shock, you see this on the monitor:



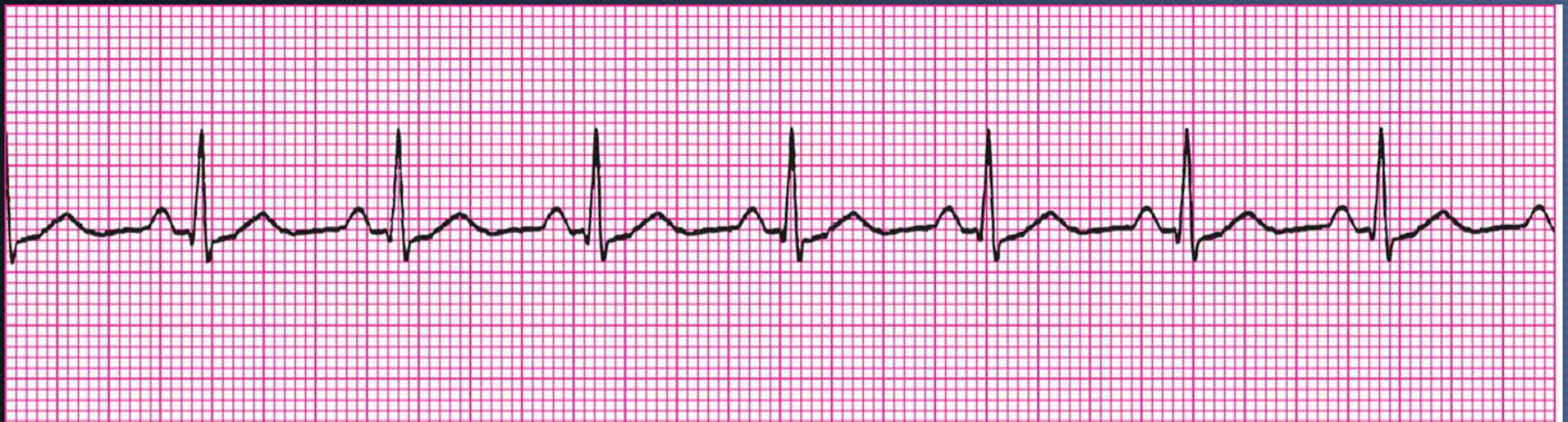

- What do you do?

- After 2 minutes of CPR, you have a pulse!
- ROSC Protocol?
  - Manage Airway
  - If unable to follow commands, Chill Out!
    - Cold fluids
    - Maintain Map 90-100
  - Mag Sulfate 4 gms over 15 minutes



- Use the 5 step process!
- Narrow down the options!
- Follow ACLS protocol



# QUESTIONS?

FergusonJ@cvcc.vccs.edu