Radiographic Manifestations of Tuberculosis

A Primer for Clinicians



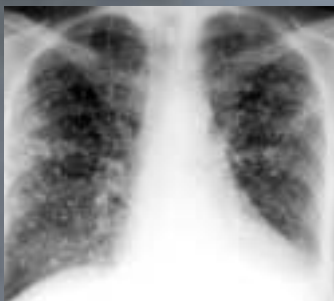

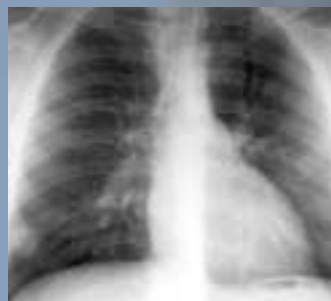

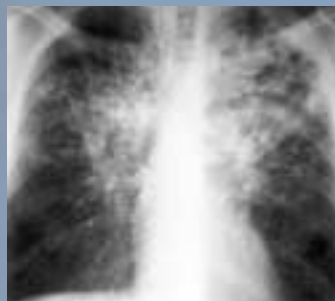

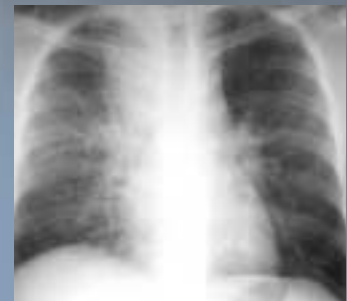

Charles L. Daley, MD
Michael B. Gotway, MD
Robert M. Jasmer, MD



FRANCIS J. CURRY NATIONAL TUBERCULOSIS CENTER